

Atypical Presentation of IPEX Syndrome

Alexander Sidhom MD¹, Syed Kamal MD², Katja Weinacht MD PhD³, Yael Gernez-Goldhammer MD PhD³, Bindu Sathi MD², Rosa Bacchetta MD³

¹University of California San Francisco-Fresno Department of Pediatrics, ²Valley Children's Hospital Departments of Nephrology and Hematology/Oncology, ³Stanford University Departments of Allergy/Immunology and Stem Cell Transplantation

IPEX Syndrome

- Immune Dysregulation
- Polyendocrinopathy
- Enteropathy
- X-linked inheritance

Clinical Features

- Classic triad:
 - Watery diarrhea
 - Endocrinopathy
 - Eczematous dermatitis
- Can include additional autoimmune manifestations
- Usually presents within 1st year of life
- Treatment: HSCT and immunosuppression

Pathogenesis

- FOXP3 gene mutation
- Impaired regulatory T-cell function, specifically regulatory T cells
- Failure of immune tolerance → uncontrolled proliferation of effector T cells and alterations in signaling responses of T-cell receptors

Case Presentation

- 13 year old male presenting to ED with worsening periorbital edema and development of anasarca
 - Nephrotic syndrome diagnosed at 9 years of age
- Initial pertinent labs
 - Anemia (Hgb 8.5 gm/dl)
 - Thrombocytopenia (23×10^3)
 - Hyponatremia
 - Elevated Cr
 - Hypoalbuminemia
 - Proteinuria and hematuria

Initial management

- Methylprednisolone, albumin, and furosemide
- Admission to ICU given severity of presentation
 - Acute renal failure
 - Respiratory distress with findings of pulmonary edema and bilateral pleural effusions
- Renal biopsy
 - Acute tubular necrosis and focal segmental glomerulosclerosis → initiation of tacrolimus
- Bone marrow biopsy: Hypocellular marrow (<10% cellularity) for age



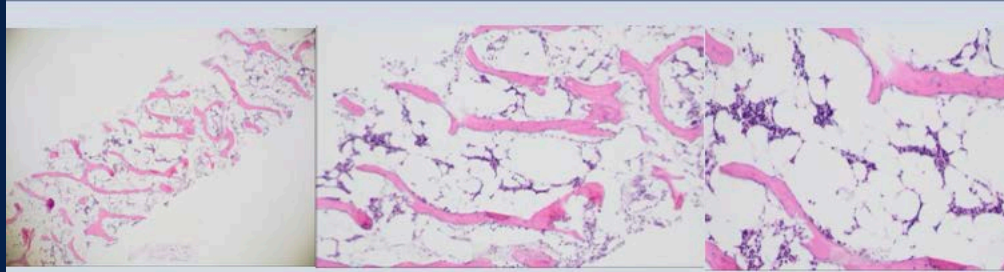

Figures 1-3: Bone marrow biopsy specimens showing markedly hypocellular marrow (<5% cellularity) with minimal hematopoiesis, consistent with aplastic anemia

Investigations

Hemoglobin	6.7 g/dL
Platelet count	19.0 10^3 /mcL
Reticulocyte count	0.034 10^6 mg/dL
Creatinine	1.38 mg/dL
Fanconi anemia panel	Negative
FISH & cytogenetics testing	Negative
Platelet antibodies pane, indirect	Negative
Bone marrow failure panel	Negative
PNH study	Negative

ANCA (MPO/PR3) antibodies	Negative
ADAMTS-13 activity	Negative
T-cell interleukin proliferation panel	Negative
T-cell spectratyping	Normal CD3+ total, CD4+ T cell and CD8+ T cell counts
FOXP3 protein expression	Not detectable
PID Invitae panel	VUS ZAP70, CF3R, MAP3K14,
GAD antibody	5.3 IU/mL
IA-2 antibody	>120.0 U/mL

Management

- Significant clinical response to tacrolimus and prednisone
- Resolution of anemia, thrombocytopenia, FSGS, and proteinuria
- Referral for HSCT to prevent disease progression

Discussion

- Unusual case of IPEX syndrome
 - Late onset of age
 - Uncommon organ involvement
- Significant clinical improvement with tacrolimus and steroids
 - Both his aplastic anemia and nephrotic syndrome in remission
 - Sirolimus initially considered, but avoided due to potential renal podocyte toxicity

Discussion

- Reasons for consideration of stem cell transplantation
 - Reduce risk of developing type 1 diabetes
 - Longer interval of free disease
 - Indication given SAA with known HLA compatible donor
- Rarity of such cases makes treatment challenging, and requires careful consideration of both HSCT and immunosuppressive therapy.

References

1. Tan QKG, Louie RJ, Sleasman JW. IPEX Syndrome. 2004 Oct 19 [Updated 2018 Jul 19]. In: Adam MP, Mirzaa GM, Pagon RA, et al., editors. GeneReviews® [Internet]. Seattle (WA): University of Washington, Seattle; 1993-2022.
2. Barzaghi, Federica, and Laura Passerini. “IPEX Syndrome: Improved Knowledge of Immune Pathogenesis Empowers Diagnosis.” *Frontiers in Pediatrics*, vol. 9, 2021, <https://doi.org/10.3389/fped.2021.612760>.
3. Consonni F, Ciullini Mannurita S and Gambineri E (2021) Atypical Presentations of IPEX: Expect the Unexpected. *Front. Pediatr.* 9:643094. doi: 10.3389/fped.2021.643094
4. Clinical and molecular features of the immunodysregulation, polyendocrinopathy, enteropathy, X linked (IPEX) syndrome
5. Boussetta, Abir et al. “Kidney Involvement in a Child with Autoimmune Disease: Answers.” *Pediatric nephrology (Berlin, West)* 36.11 (2021): 3643–3644. Web.

Thank you! Any Questions?

